

**Δρ. Γιάννης Β. Κολοκασίδης**  
Ακτινολόγος  
Ακτινογραφίες, υπερήχοι, μαστογραφίες,  
Οστεοπόρωση, επεμβατική ακτινολογία



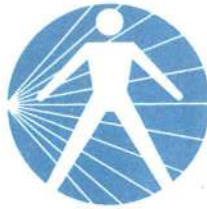

**Dr. Yiannis V. Kolocassides**  
Radiologist  
X-rays, ultrasound, mammography,  
Osteoporosis test, interventional radiology

Λεωφ. Διγ. Ακρίτα 46, Διαμ. 21  
1061 Λευκωσία  
τηλέφωνο: 22765440  
τέλεφαξ: 22765402

46, Dig. Akritas Ave., Flat 21  
1061 Nicosia  
telephone: 22765440  
telefax: 22765402

Wednesday, June 26, 2013

Eleni Alexiou

Bone mineral density examination

## REPORT

Osteopenia of all examined structures is measured.

When the values are age matched osteopenia of L1, L2, L4, the femur wards and trochanter is calculated.

	<b>T-score</b>	<b>Z-score</b>
<b>L1-L4</b>	<b>-1.7</b> (ήλικων -2,9)	<b>-1.1</b> (ήλικων -2,4)
<b>Total femur</b>	<b>-1.9</b> (ήλικων -1,9)	<b>-1.4</b> (ήλικων -1,6)

Control BMD examination in two years is recommended.

Yiannis Kolocassides