

Δρ. Γιάννης Β. Κολοκασίδης
Ακτινολόγος
Ακτινογραφίες, υπερήχοι, μαστογραφίες,
Οστεοπόρωση, επεμβατική ακτινολογία



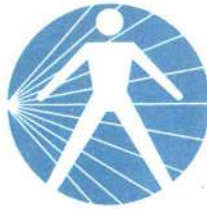

Dr. Yiannis V. Kolocassides
Radiologist
X-rays, ultrasound, mammography,
Osteoporosis test, interventional radiology

Λεωφ. Διγ. Ακρίτα 46, Διαμ. 21
1061 Λευκωσία
τηλέφωνο: 22765440
τέλεφαξ: 22765402

46, Dig. Akritas Ave., Flat 21
1061 Nicosia
telephone: 22765440
telefax: 22765402

Wednesday, June 26, 2013

Eleni Alexiou

Bone mineral density examination

REPORT

Osteopenia of all examined structures is measured.

When the values are age matched osteopenia of L1, L2, L4, the femur wards and trochanter is calculated.

	T-score	Z-score
L1-L4	-1.7 (ήλικα -2,9)	-1.1 (ήλικα -2,4)
Total femur	-1.9 (ήλικα -1,9)	-1.4 (ήλικα -1,6)

Control BMD examination in two years is recommended.

Yiannis Kolocassides